Toothache of Cardiac Origin

Marcelo Kreiner, DDS
Assistant Professor
Department of General and Oral
    Physiology
Faculty of Odontology
University of Uruguay
Montevideo, Uruguay

Head, Orofacial Pain Area
Uruguayan Society of Stomatology
Uruguayan Dental Association
Montevideo, Uruguay

Jeffrey P. Okeson, DMD
Professor and Director
Orofacial Pain Center
University of Kentucky College of
    Dentistry
Lexington, Kentucky

Correspondence to:
Dr Marcelo Kreiner
Ramon Masini 3381 ap 601
Montevideo 11300
Uruguay
Fax: 598 2 9012860
E-mail: mkreiner@netgate.com.uy

Pain referred to the orofacial structures can sometimes be a diagnostic challenge for the clinician. In some instances, a patient may complain of tooth pain that is completely unrelated to any dental source. This poses a diagnostic and therapeutic problem for the dentist. Cardiac pain most commonly radiates to the left arm, shoulder, neck, and face. In rare instances, angina pectoris may present as dental pain. When this occurs, an improper diagnosis frequently leads to unnecessary dental treatment or, more significantly, a delay of proper treatment. This delay may result in the patient experiencing an acute myocardial infarction. It is the dentist's responsibility to establish a proper diagnosis so that the treatment will be directed toward the source of pain and not to the site of pain. This article reviews the literature concerning referred pain of cardiac origin and presents a case report of toothache of cardiac origin.
J OROFAC PAIN 1999;13:201–207.

Key words: cardiac pain, referred pain, nonodontogenic toothache, heterotopic pain, orofacial pain

M any different types of pain disorders are felt in the orofacial structures. The clinician managing orofacial pain must always be aware of the many possibilities so that a proper diagnosis is established. Too often an improper diagnosis leads to ineffective and unnecessary therapy. This is the greatest challenge for the clinician. One of the most common pain complaints routinely seen in the dental office is toothache. Toothaches of dental origin, such as pulpal and periodontal, are routinely managed well in the dental office. Some toothaches, however, are nonodontogenic, meaning that although the patient reports pain in the tooth, the actual source is not dental but instead originates from another location. These types of pains are called *heterotopic pains*. Heterotopic pains need to be identified before treatment is begun, since the success of a therapy depends upon locating the true source of the pain, not the site of the pain. One possible source of heterotopic toothache is cardiac pain. This type of pain needs to be identified immediately, not only to avoid inappropriate dental therapy, but also to ensure that the patient is referred to the proper health care professional for appropriate therapy. This paper will highlight the pathophysiology of cardiac pain referral and the clinical presentation of toothache of cardiac origin.

The Pathophysiology of Cardiac Pain

In recent years, researchers have tried to better understand the origin and mechanisms that underlie cardiac pain, such as angina pectoris, and the common complaints of associated pain referral. The contributions of cardiac nociceptors, chemical mediators, afferent pathways, and central neural mechanisms are some of the most important topics that have been investigated. Although the underlying mechanisms of cardiac pain are still poorly understood, most data suggest that ischemia of the heart muscle is the main cause of cardiac pain.[1–3] In experimental conditions, coronary artery occlusion activates cardiac afferent nerves.[4–6] The peripheral biochemical changes that occur during cardiac ischemia include alterations in tissue concentrations of bradykinin, serotonin, adenosine, potassium, and prostaglandins.[7–11]

It is still unknown which specific chemical mediators released during coronary occlusion are responsible for evoking painful sensations. Attempts to identify a single mediator causing nociceptive stimulation have failed[3]; therefore, it is likely that multiple nociceptive mediators are released simultaneously. Bradykinin is believed to be the most important mediator of cardiac pain.[12,13] Veelken et al[14] showed that cardiac bradykinin elicits a sympathoexcitatory reflex, supporting the idea that this chemical mediator may increase sympathetic activity during cardiac ischemia. It is interesting to note that bradykinin alone does not produce pain in experimental animals,[15–17] suggesting that it may play only a supportive role in cardiac pain.

Serotonin has also been studied as an important chemical mediator of cardiac pain. Intracoronary injections of serotonin in lightly anesthetized dogs cause pseudo-affective responses indicative of pain.[18] Serotonin blood concentrations increase after experimental coronary occlusion or after angina attacks,[19] suggesting its involvement as a mediator of cardiac pain. There is evidence that adenosine is also a mediator in angina. Coronary sinus concentrations of adenosine are elevated following myocardial ischemia, and after intravenous administration of adenosine, angina pectoris–like pain was reported in healthy volunteers.[20,21] The existing data suggest that this mediator can sensitize afferent cardiac nerves during painful cardiac ischemia.[22] Potassium has also been shown to participate in angina pectoris mechanisms. Extracellular potassium concentration in myocardial tissue increases rapidly after cardiac ischemia.[23] However, the potassium release is often within

physiologic ranges during ischemia and may not be sufficient to induce angina.

It is widely accepted that the pathway of cardiac nociception produced by ischemia is by way of the cardiac sympathetic afferent system.[24–26] However, the idea that only sympathetic fibers are responsible for this transmission has been challenged by several reports. These studies have shown that only 50 to 60% of patients who underwent sympathectomy reported complete relief from angina pectoris, while 40% reported partial relief and 10 to 20% reported no relief at all.[3]

Vagal afferent involvement in pain transmission from the ischemic heart is not clear, but a review of clinical and experimental reports[27–29] suggests that it can play an important role. After consideration of the anatomic distribution of the sympathetic and vagal fibers, it has been speculated that angina may be primarily the result of sympathetic afferent activation in the anterior surface of the heart, while vagal afferent could be activated on the inferior-posterior surface.[3]

Angina pain is a common clinical manifestation of coronary disease. Myocardial ischemia, however, should not be considered synonymous with angina pectoris.[30] More than 25% of myocardial infarctions may be asymptomatic, and in some cases "silent" infarctions are detected only by pathologic findings on a routine electrocardiogram (EKG).[31] Patients who experience "non-silent" acute myocardial ischemia may present with a variety of clinical symptoms.

Cardiac Pain Referral

The central processing of nociception arising from the heart during ischemia involves complex mechanisms. Several reports have shown that cardiac afferents and somatic inputs from the upper limbs, chest, and face converge on spinothalamic tract neurons in the central nervous system (CNS).[13,32,33] Convergence mechanisms and central sensitization in the trigeminal complex have also been suggested as an explanation for the referral of pain to the orofacial structures (Fig 1). As cardiac nociceptive input enters the CNS and ascends to the higher centers for evaluation and interpretation, adjacent central neurons in the region of convergence can also become activated. This results in the stimulation of these adjacent nociceptive neurons, which are not directly involved with the primary source of pain. As the information ascends, the cortex can misinterpret this data as pain in another site (heterotopic pain). Thus, pain can be felt in the region
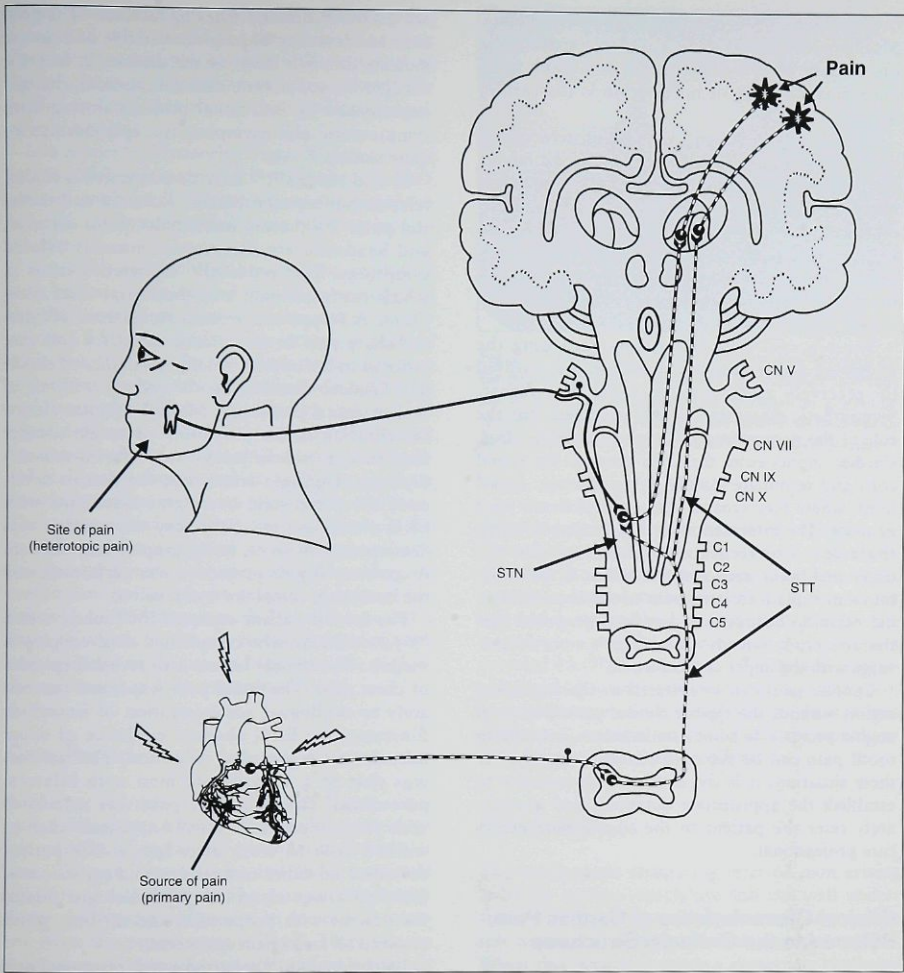

Fig 1 This figure simplistically illustrates a possible mechanism responsible for pain referral from cardiac ischemia to a tooth. Nociceptive input originates in the cardiac muscle. This input is carried by the primary visceral afferent neurons to the CNS, and then the input ascends by way of the spinothalamic tract (STT). Note that when the input passes by the spinal tract nucleus (STN), it converges on interneurons in the medullary dorsal horn of the spinal tract nucleus. This convergence centrally excites second-order trigeminal neurons that normally carry sensory input from a tooth. As this information ascends to the cortex, it is perceived by the cortex as pain felt coming from the tooth. The tooth represents a site of pain (heterotopic pain), while the primary source of the nociception is the cardiac muscle (primary pain). CN = cranial nerve. Adapted from Okeson[36p72] with permission of the publisher.

of the mandible secondary to cardiac ischemia. More specifically, as depicted in this article, pain can actually be felt in the region of a tooth when the primary source of nociception is the cardiac muscle.

Deep pain input from visceral structures has been demonstrated to converge in specific lamina of the dorsal horn and trigeminal spinal tract nucleus, with other primary afferent neurons carrying input from trigeminal structures.[34] This convergence of input leads to the possibility that nociceptive input from visceral structures, such as the heart, can lead to pain referral in the trigeminal region.

There is still scientific debate regarding the peripheral and central neural mechanisms involved in referred pain arising from the heart. Sympathetic fibers are clearly involved, but the role of the parasympathetic system is not as clear. Cardiac inputs enter the CNS through the spinal cord and terminate mainly in the thoracic dorsal horn, where they synapse with spinothalamic tract neurons. The information is then projected to the thalamus. Convergence mechanisms into the trigeminal brain stem complex and/or in the thalamus can explain referred pain to the face. In anginal occipital headache, it has been proposed that thoracic input ascends via Lissauer's tract to converge with the upper cervical input.[35]

Cardiac pain can be referred to the trigeminal region without the typical clinical presentation of angina pectoris. In some rare instances, jaw and/or tooth pain can be the only clinical complaint. In these situations it is the dentist's responsibility to establish the appropriate diagnosis and immediately refer the patient to the appropriate health care professional.

Clinical Characteristics of Cardiac Pain Referred to the Orofacial Structures

The clinician should always assess the patient's pain complaint by evaluating the pain location and its quality, intensity, and duration. The clinician should also consider any aggravating, relieving, and radiating factors.[36] Typically, cardiac pain is localized in the sternal region and left side of the chest. The pain can frequently radiate to the neck, left arm, shoulder, jaw, teeth, eyes, and head.[37,38]

The duration of the attack can vary from a few minutes to 1 or 2 hours. The primary precipitating factor is usually physical effort, but the patient may not associate the pain with any cardiac source. Rest and sublingual nitroglycerin tablets

are the most common relieving factors.[37] The presence and intensity of pain are variable and do not indicate different levels of the disease. In fact, the cardiac hemodynamic and mechanical changes experienced by individual patients during both symptomatic and asymptomatic episodes can be quite similar.[39]

Several reports[40–45] have demonstrated a clinical relationship between cardiac ischemia and orofacial pain. Toothache, mandibular pain, ear pain, and headache are the most commonly related symptoms. Tzukert et al[40] reported 3 cases in which orofacial pain was the initial chief complaint. A 56-year-old woman complained of bilateral sharp pain in the anterior maxillary area that radiated to the infraorbital region, neck, and shoulder. Clinical examination showed no evidence of oral or dental pathology. Marked dyspnea alerted the clinician to the possibility of cardiovascular involvement, and the patient was referred to a cardiologist. During a stress test, the patient developed the facial pain complaint associated with EKG abnormalities. Coronary obstruction was demonstrated with an arteriographic examination. A coronary bypass procedure was performed, and the facial pain complaint was resolved.

The second patient reported by Tzukert was a 79-year-old man who complained of severe pain in the jaw. The clinical history also revealed episodes of chest pain. The facial pain responded immediately to sublingual administration of isosorbide dinitrate. An EKG showed evidence of acute inferolateral myocardial infarction. The last case was that of a 67-year-old man with bilateral paroxysmal jaw pain. The pain was associated with physical effort. It usually appeared when he walked back to work after lunch. The patient described no other complaints, and no source of facial pain was identified. A cardiologist treated the patient with propanolol and nitrites, which resolved all facial pain symptoms.

Batchelder et al[41] reported a case of anginal pain limited to the mandible, in which a misdiagnosis resulted in unnecessary dental treatment and a delay in appropriate management. This was a 71-year-old male who complained to his dentist of dental pain. The pain was initially diagnosed as odontogenic, secondary to pulp disease in a mandibular first premolar. Endodontic treatment was performed, but the pain did not resolve. The patient was then referred for diagnostic consultation, which revealed a history of chest pain and possible cardiac involvement. The patient also reported left shoulder and clavicular region pain that was relieved by rest. An EKG showed severe

injury to the anterior wall and ischemia when compared with an EKG taken 1 year earlier. Coronary angiography showed 90% occlusion of the left anterior descending coronary artery. The patient reported that nitroglycerin medication took away the pain.

In a report by Penarocha Diago et al, 2 cases of left mandibular pain were presented.[42] Both patients were finally diagnosed as suffering from ischemic cardiopathy, which was referring pain to the face.

Headache and ear pain can also be correlated with coronary disease and should be included in the differential diagnosis. Takayanagi et al[43] reported 2 fatal cases of angina pectoris in patients who complained primarily of headache. Grace et al[35] reported a case of angina manifesting as vertex and occipital headache provoked by exercise and relieved by rest. After bypass surgery the patient became pain-free. Ishida et al[44] reported a 64-year-old male who complained of headache, without chest pain, at the onset of a myocardial infarction. The authors concluded that the headache was due to referred pain rather than a generalized vasospastic disorder. At this time, the underlying mechanisms of headache related to myocardial ischemia are still not clear. Rothwell[45] reported 2 cases in which cardiac ischemia presented with pain confined to the ear. In both cases the diagnosis was missed and the treatment delayed.

Case Report

A 63-year-old man reported to the dental office with a complaint of moderate to severe pain in the left mandibular molar and premolar dentoalveolar area. The pain was episodic and had a consistent duration of 1 to 2 hours. The pain occurred every day in the evening and tended to decrease in intensity when the patient went to sleep. There was no pain upon awakening, and the patient remained pain-free until the next evening. In the same location as the pain was a periodontally compromised fixed partial denture with mobility. The local dental conditions made the diagnosis more difficult, since a local source of pain was certainly possible (Fig 2). Although dental pain was the chief complaint, upon questioning, the patient revealed a recent history of thoracic pain that irradiated to the left arm. The patient was immediately referred to a cardiologist, who performed an EKG. The result of this test was normal. Since the clinical characteristics of the pain were atypical for dental or periodontal sources and the recent history of
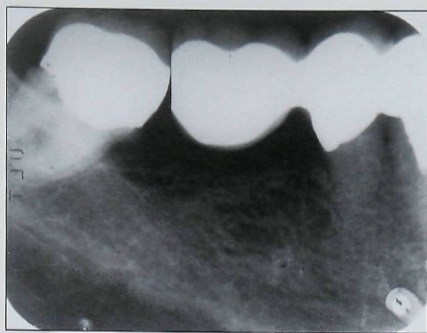

Fig 2   Periapical radiograph of the region reported by the patient as painful. The periodontal condition and cantilever fixed partial denture add suspicion to a possible dental diagnosis. The history and clinical characteristics of the pain, however, did not confirm a dental etiology.

possible angina pectoris had been reported, no dental therapy was performed immediately. Instead, the patient was asked to report to the emergency unit of the hospital the next time he felt any chest, mandible, or tooth pain. During the next pain episode, cardiologic examination revealed EKG abnormalities. Subsequently, angiographic studies were performed and revealed coronary occlusion. An angioplastic procedure was performed, which resolved both the coronary occlusion and the tooth pain (Fig 3).

Conclusions

The mechanisms underlying referred pain arising from the cardiac muscle are still not well understood. On occasion, ischemic heart disease can be felt primarily as an orofacial pain complaint. When this occurs, it poses a diagnostic challenge for the clinician. An understanding of the pathologic mechanisms and clinical features of cardiac pain and referred pain is essential for a correct diagnosis. An improper diagnosis can lead to unnecessary dental treatment or, even more significant, a delay of proper treatment that may lead to an acute myocardial infarction. The clinician must be able to differentiate the site of pain from the source of pain so that treatment will be properly directed toward the source of pain.[36]

Angina pectoris typically presents as substernal pain radiating to the left arm, shoulder, and/or neck. When this occurs, a differential diagnosis is

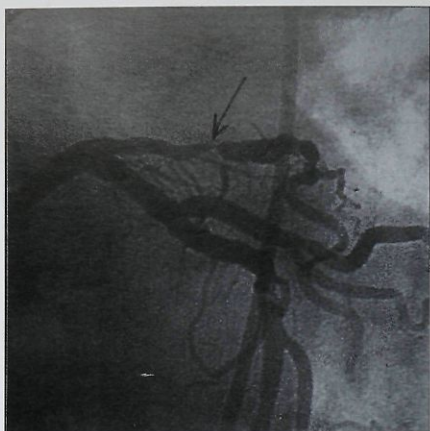

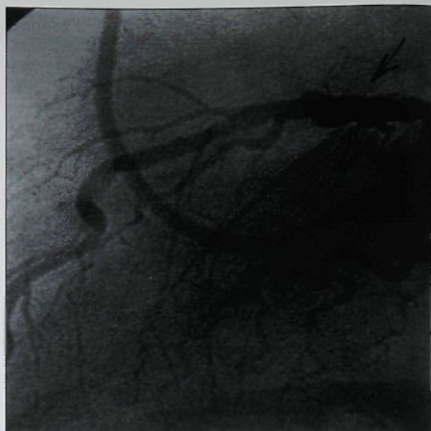

Figs 3a and 3b Photographs that reveal the patient's coronary arteries as depicted in angiograms. (*Left*) Angiogram before the angioplasty. Note the marked constriction of the coronary vessel before the procedure (*arrow*). (*Right*) Angiogram after the angioplasty. Note the return of the vessel to its normal size (*arrows*).

not extremely difficult. However, occasionally, a patient with angina may present with orofacial pain as the main complaint.[35,41,43,46] In such cases, a thorough history is the major clue in establishing the proper diagnosis. The quality of pain and its location, duration, intensity, and precipitating and ameliorating factors are the main clues that will lead to the correct diagnosis. A complete review of systems is also helpful.

When toothache is the primary pain complaint, local anesthesia of the tooth is often a helpful diagnostic aid. When profound anesthesia of the tooth is achieved without a reduction in pain, pain referral should be suspected. One possible source of this referral is the cardiac muscle. In a potential cardiac patient, local anesthetic without a vasoconstrictor should be used. Often the diagnosis can be confirmed by the development of pain concurrent with hemodynamic and electrocardiographic changes.[40] Sublingual administration of nitroglycerin can also be used as a diagnostic test, but this is best done by the cardiologist. The patient's age and sex are also important considerations, since cardiac pain is most common in males 50 to 70 years old. These conditions, however, can occur in younger patients.[46] When the clinician suspects that a toothache is of cardiac origin, the patient should be immediately referred for appropriate medical care.

References

1. Marcus ML. Effects of coronary occlusion on myocardial reperfusion in the coronary circulation in health and disease. In: Marcus ML (ed). The Coronary Circulation in Health and Disease. St Louis: McGraw-Hill, 1983: 191–220.

2. Friesinger GC, Robertson RM. Haemodynamics in stable angina pectoris. In: Julian DE (ed). Angina Pectoris. Edinburgh: Churchill Livingstone, 1985:25–37.

3. Meller ST, Gebhart GF. A critical review of the afferent pathways and the potential chemical mediators involved in cardiac pain. Neuroscience 1992;48(3):501–524.

4. Thorén PN. Activation of left ventricular receptors with nonmedullated vagal afferent fibers during occlusion of a coronary artery in the cat. Am J Cardiol 1976; 37:1046–1051.

5. Thames MD, Klopfenstein HC, Abboud FM, Mark AL, Walker JL. Preferential distribution of inhibitory cardiac receptors with vagal afferents to the inferoposterior wall of the left ventricle activated during coronary occlusion in the dog. Circulation Res 1978;43:512–519.

6. Kullman R. Cardiovascular reflexes controlling regional sympathetic outflow during coronary artery occlusion. Basic Res Cardiol 1982;77:507–519.

7. Foreman RD. Mechanisms of cardiac pain. An Rev Physiol 1999;61:143–167.

8. Hashimoto K, Hirose M, Furukawa S, Hayakawa H, Kimura E. Changes in hemodynamics and bradykinin concentration in coronary sinus blood in experimental coronary artery occlusion. Jap Heart J 1977;18:679–689.

9. Hirsh PD, Hillis LD, Campbell WB, Firth BG, Willerson JT. Release of prostaglandins and thromboxane into the coronary circulation in patients with ischemic heart disease. New Eng J Med 1981;304:685–691.

10. Edlund A, Fredholm BB, Patrignani P, Patrono C, Wennmalm A, Wennmalm M. Release of two vasodilators, adenosine and prostacyclin, from isolated rabbit hearts during controlled hypoxia. J Physiol (Lond) 1983;340:487–501.

11. Fredholm BB, Sollevi A. Cardiovascular effects of adenosine. Clin Physiol 1986;6:1–21.

12. Baker DG, Coleridge HM, Coleridge JCG, Nerdrum T. Search for a cardiac nociceptor: Stimulation by bradykinin of sympathetic afferent nerve endings in the heart of the cat. J Physiol (Lond) 1980;306:519–536.

13. Blair RW, Weber RN, Foreman RD. Responses of thoracic spinothalamic neurons to intracardiac injection of bradykinin in the monkey. Circulation Res 1982; 51:83–94.

14. Veelken R, Glabasnia A, Stetter A, Hilgers KF, Mann JF, Schmieder RE. Epicardial bradykinin B2 receptors elicit a sympathoexcitatory reflex in rats. Hypertension 1996;28(4):615–621.

15. Malliani A, Pagani M, Pizzinelli P, Furlan R, Guzzetti S. Cardiovascular reflexes mediated by sympathetic afferent fibers. J Auton Nerv Syst 1983;7:295–301.

16. Pagani M, Pizzinelli P, Furlan R, Guzzetti S, Rimoldi O, Sandrone G, Malliani A. Analysis of the pressor sympathetic reflex produced by intracoronary injections of bradykinin in conscious dogs. Circulation Res 1985;56:175–183.

17. Gutterman DD, Pardubsky PD, Pettersen M, Marcus ML, Gebhart GF. Thoracic spinal neuron responses to repeated myocardial ischemia and epicardial bradykinin. Brain Res 1998;790:293–303.

18. Guzman F, Braun C, Lim KS. Visceral pain and the pseudoaffective response to intra-arterial injection of bradykinin and other agents. Arch Int Pharmacodyn Ther 1962;136:353–384.

19. Puri VK, Rawat A, Sharma A, Mehrotra A, Hasan M, Shanker K, et al. Sulphinpyrazone and the platelet serotonergic mechanism in ischemic heart disease. Br Med J 1986;293:591–593.

20. Remme WJ, Van Den Berg R, Mantel M, Cox PH, Van Hoogenhuyze DC, Krauss XH, et al. Temporal relation of changes in regional coronary flow and myocardial lactate and nucleotide metabolism during pacing-induced ischemia. Am J Cardiol 1986;58:1188–1194.

21. Sylven C, Jonzon B, Edlund A. Angina pectoris-like pain provoking by iv bolus of adenosine: Relationship to coronary sinus blood flow heart rate and blood pressure in healthy volunteers. Eur Heart J 1989;10:48–54.

22. Sylven C. Neurophysiological aspects of angina pectoris. Z Kardiologie 1997;86(suppl 1):95–105.

23. Webb SC, Canepa-Anson R, Rickards AF, Poole-Wilson PA. Myocardial potassium loss after acute coronary occlusion in human. J Am Coll Cardiol 1987;9:1230–1234.

24. White JC. Cardiac pain: Anatomic pathways and physiological mechanisms. Circulation 1957;16:644–655.

25. Staszewska-Barezac J, Dusting FJ. Sympathetic cardiovascular reflex initiated by bradykinin-induced stimulation of cardiac pain receptors in the dog. Clin Exp Pharm Physiol 1977;4:443–452.

26. Pal P, Koley J, Bhattacharya S, Gupta JS, Koley B. Cardiac nociceptors and ischemia: Role of sympathetic afferents in cat. Jap J Physiol 1989;39:139–144.

27. Cannon WB. A method of stimulating autonomic nerves in the unanesthetized cat with observations on the motor and sensory effects. Am J Physiol 1933;105:366–372.

28. Meller ST, Lewis SJ, Ness TJ, Brody MJ, Gebhart GF. Vagal afferent-mediated inhibition of a nociceptive reflex by intravenous serotonin in the rat. Brain Res 1990;524:90–100.

29. James TN. A cardiogenic hypertensive chemoreflex. Anesth Analg 1989;69:633–646.

30. Appels A. Psychological prodromata of myocardial infarction and sudden death. Psychother Psychosom 1980; 34:187–195.

31. Kannel WB, Abbott RD. Incidence and prognosis of unrecognized myocardial infarction. An update on the Framingham study. N Engl J Med 1984;311(18): 1144–1147.

32. Blair RW, Weber RN, Foreman RD. Responses of thoracic spinoreticular and spinothalamic cells to intracardiac bradykinin. Am J Physiol 1984;246:H500–H507.

33. Ammons WS, Girardot M, Foreman RD. Effects of intracardiac bradykinin on T2-T5 medial spinothalamic cells. Am J Physiol 1985;249:R147–R152.

34. Sessle BJ, Hu JW, Amano N, Zhong G. Convergence of cutaneous tooth pulp, visceral, neck and muscle afferents onto nociceptive and non-nociceptive neurons in trigeminal subnucleus caudalis (medullary dorsal horn) and its implication for referred pain. Pain 1986;27:219–235.

35. Grace A, Horgan J, Breatnach K, Staunton H. Anginal headache and its basis. Cephalalgia 1997;17(3):195–196.

36. Okeson JP. Bell's Orofacial Pains, ed 5. Chicago: Quintessence, 1995:61–89.

37. Begin A, Emdin M, Mazzei MG, Baroni M, Accarino M, et al. Clinical characteristics of anginal pain in man. Funct Neurol 1989;4(1):43–45.

38. Godefroy NJ, Batisse JP. Douleurs dentaires et douleurs cardiaques. Rev Franc d'Endodontie 1990;9(1):17–21.

39. Chierchia S, Lazzari M, Freedman B, Bruneli C, Masseri A. Impairment of myocardial perfusion and function during painless myocardial ischemia. J Am Coll Cardiol 1983;1:924–930.

40. Tzukert A, Hasin Y, Sharav Y. Orofacial pain of cardiac origin. Oral Surg Oral Med Oral Pathol 1981; 51(5):484–486.

41. Batchelder BJ, Krutchkoff DJ, Amara J. Mandibular pain as the initial and sole clinical manifestation of coronary insufficiency: Report of cases. J Am Dent Assoc 1987;115(5):710–712.

42. Penarocha Diago M, Silvestre Donat FJ, Rodriguez Gil R. Douleur faciale d'origine cardiaque. Rev Stomatol Chir Maxillofac 1990;91(6):477–479.

43. Takayanagi K, Fujito T, Morooka S, Takabatake Y, Nakamura Y. Headache angina with fatal outcome. Jpn Heart J 1990;31(4):503–507.

44. Ishida A, Sunagawa O, Touma T, Shinazato Y, Kawazoe N, Fukiyama K. Headache as a manifestation of myocardial infarction. Jpn Heart J 1996;37(2):261–263.

45. Rothwell PM. Angina and myocardial infarction presenting with pain confined to the ear. Postgrad Med J 1993;69(810):300–301.

46. Natkin E, Harrington GW, Mandel MA. Anginal pain referred to the teeth. Oral Surg 1975;40(5):678–680.